

1-1-2007

## Validity of clinical diagnosis in isolated laryngomalacia in infants with congenital stridor

W. Wachiraphaet

R. Samransamruajkit

J. Deerojanawong

S. Sritippayawan

N. Prapphal

Follow this and additional works at: <https://digital.car.chula.ac.th/clmjjournal>



Part of the [Medicine and Health Sciences Commons](#)

---

### Recommended Citation

Wachiraphaet, W.; Samransamruajkit, R.; Deerojanawong, J.; Sritippayawan, S.; and Prapphal, N. (2007) "Validity of clinical diagnosis in isolated laryngomalacia in infants with congenital stridor," *Chulalongkorn Medical Journal*. Vol. 51: Iss. 1, Article 2.

Available at: <https://digital.car.chula.ac.th/clmjjournal/vol51/iss1/2>

This Article is brought to you for free and open access by the Chulalongkorn Journal Online (CUJO) at Chula Digital Collections. It has been accepted for inclusion in Chulalongkorn Medical Journal by an authorized editor of Chula Digital Collections. For more information, please contact [ChulaDC@car.chula.ac.th](mailto:ChulaDC@car.chula.ac.th).

## Validity of clinical diagnosis in isolated laryngomalacia in infants with congenital stridor

Withan Wachiraphaet\*

Rujipat Samransamruajkit\* Jitladda Deerojanawong\*

Suchada Sritippayawan\* Nuanchan Prapphal\*

**Wachiraphaet W, Samransamruajkit R, Deerojanawong J, Sritippayawan S, Prapphal N.**  
**Validity of clinical diagnosis in isolated laryngomalacia in infants with congenital stridor.**  
**Chula Med J 2007 Jan; 51(1): 13 - 25**

- Objective** : *To determine the accuracy of clinical diagnosis for isolated laryngomalacia in infants with congenital stridor and to further identify the clinical predictors of other associated airway anomalies in infants with laryngomalacia.*
- Subjects and Methods** : *We retrospectively reviewed medical records of patients who underwent complete flexible fiberoptic bronchoscopy (FFB) under the indication of congenital stridor and suspected to have laryngomalacia at King Chulalongkorn Memorial Hospital during January 2000 – December 2004 (5 years).*
- Results** : *One hundred and twenty-six infants presented with congenital stridor were identified. According to the inclusion criterias, 38 infants with clinical diagnosis of laryngomalacia were recruited. There were 23 boys and 15 girls. The median age at diagnosis was 4 months (9 days – 35 months); the median age at the onset of stridor was 0.5 month (birth – 12 months) and the median duration of stridor was 2.5 months (7 days – 30 months). The patients were classified into 3 groups, namely:*

*isolated laryngomalacia 18 cases (47.4 %), laryngomalacia with associated airway anomalies 13 cases (34.2 %), and non laryngomalacia 7 cases (18.4 %). The typical clinical symptoms of isolated laryngomalacia including stridor related to body position or activity, absence of feeding problems, normal growth and absence of hoarseness were 50.0 %, 53.8 % and 51.6 % of sensitivity, specificity and accuracy, respectively. Six patients with typical clinical features of isolated laryngomalacia had associated airway anomalies. These anomalies were tracheomalacia (4), vocal cord paralysis (1) and subglottic stenosis (1). Our study demonstrated that wheezing was the only single clinical sign which can predict the presence of associated airway anomalies in infants with laryngomalacia with 100 specificity and 71% accuracy.*

**Conclusions** : *Isolated laryngomalacia can be accurately diagnosed by typical clinical presentation in 51% of infants with congenital stridor. Wheezing is the only significant clinical sign predicting associated airway anomalies in infants with laryngomalacia. Our study suggests that all infants with congenital stridor should undergo complete airway evaluation by FFB to exclude other airway anomalies despite having typical presentations of laryngomalacia and had no other clinical abnormalities.*

**Keywords** : *Bronchoscopy, Laryngomalacia, Congenital stridor, Clinical diagnosis.*

Reprint request: Samransamruajkit R. Department of Pediatrics, Faculty of Medicine, Chulalongkorn University, Bangkok 10330, Thailand.

Received for publication. September 25, 2006.

วิธาน วชิรแพทย์, รุจิภัตต์ สำราญสำรวงกิจ, จิตลัดดา ดีโรจนวงศ์, สุชาติ ศรีทิพย์วรรณ,  
นวลจันทร์ ปราบพาส. ความถูกต้องในการใช้ลักษณะทางคลินิกเพื่อวินิจฉัย laryngomalacia  
ในเด็กที่มีอาการหายใจเสียงดังผิดปกติแต่กำเนิด. จุฬาลงกรณ์เวชสาร 2550 ม.ค; 51(1):  
13 - 25

**วัตถุประสงค์** : เพื่อที่จะศึกษาถึงความถูกต้องของการใช้อาการและอาการแสดงใน  
การวินิจฉัย laryngomalacia ในเด็กที่มีอาการหายใจเสียงดังผิดปกติ  
แต่กำเนิด และหาลักษณะที่ช่วยในการทำนายว่ามีความผิดปกติของ  
ทางเดินหายใจอย่างอื่นร่วมด้วย

**ผู้ป่วยและวิธีการวิจัย** : การศึกษานี้เป็นการศึกษาย้อนหลัง จากบันทึกการส่องกล้องตรวจ  
ทางเดินหายใจ (fiberoptic bronchoscopy) ด้วยข้อบ่งชี้คือหายใจ  
เสียงดังผิดปกติแต่กำเนิด และสงสัยว่าจะมีภาวะอ่อนตัวของกล่องเสียง  
(laryngomalacia) ในผู้ป่วยเด็กอายุแรกเกิด-15 ปีที่เข้ารับการรักษาใน  
โรงพยาบาลจุฬาลงกรณ์ ตั้งแต่เดือนมกราคม 2543 - เดือนธันวาคม 2547

**ผลการวิจัย** : ผู้ป่วยที่มีอาการหายใจเสียงดังแต่กำเนิดที่ได้รับการส่องกล้องตรวจ  
ทางเดินหายใจทั้งหมด 126 ราย มี 38 รายที่ได้รับการวินิจฉัยจาก  
ลักษณะทางคลินิกว่าเป็น laryngomalacia เป็นเด็กชาย 23 ราย และ  
เด็กหญิง 15 ราย อายุ 9 วัน - 35 เดือน (median age 4 เดือน) ผู้ป่วย  
ส่วนใหญ่เริ่มมีอาการหายใจเสียงดังที่อายุ 15 วัน (range 0 - 12 เดือน)  
ค่ามัธยฐานของระยะเวลาที่มีเสียงหายใจผิดปกติก่อนที่จะได้รับการ  
ตรวจวินิจฉัยคือ 2.5 เดือน (7 วัน -30 เดือน) ร้อยละ 47.4 (18 ราย)  
มีความผิดปกติของกล่องเสียงอ่อนตัวอย่างเดียว ร้อยละ 34.2 (13 ราย)  
มีกล่องเสียงผิดปกติร่วมกับมีความผิดปกติแต่กำเนิดอย่างอื่นของ  
ทางเดินหายใจด้วย และร้อยละ 18.4 (7 ราย) ตรวจไม่พบความผิด  
ปกติของกล่องเสียงเลย ลักษณะทางคลินิกที่บ่งว่าผู้ป่วยน่าจะมี  
laryngomalacia เดียวคือการหายใจเสียงดังผิดปกติที่สัมพันธ์กับท่านอน  
และการเคลื่อนไหว, ไม่มีปัญหาในเรื่องการดูดนมหรือการกินอาหาร,  
มีการเจริญเติบโตที่ปกติ, ไม่มีเสียงแหบ โดยพบว่าถ้าใช้ลักษณะทาง  
คลินิكدังกล่าวในการวินิจฉัย isolated laryngomalacia จะมีความไว  
(sensitivity) ร้อยละ 50, ความจำเพาะ (specificity) ร้อยละ 53.8, และ  
ความแม่นยำ (accuracy) ร้อยละ 51.6 นอกจากนี้พบว่าผู้ป่วย 6 ราย

ซึ่งได้รับการวินิจฉัยโดยใช้ลักษณะทางคลินิกว่าเป็น *laryngomalacia* มีความผิดปกติของทางเดินหายใจอย่างอื่นร่วมด้วยคือพบว่ามี *tracheomalacia* 4 ราย, *vocal cord paralysis* 1 ราย และ *subglottic stenosis* 1 ราย สำหรับอาการแสดงที่ช่วยในการคาดเดาว่าน่าจะมี ความผิดปกติอื่น ๆ ในทางเดินหายใจผิดปกติร่วมด้วยมีเพียงอย่างเดียว คือ *wheezing* โดยมีความแม่นยำ และความจำเพาะในการวินิจฉัย ร้อยละ 71 และ 100 ตามลำดับ

สรุป

:

สามารถให้การวินิจฉัยภาวะ *laryngomalacia* ในเด็กที่หายใจเสียงดัง แต่กำเนิดได้ถูกต้องโดยการใช้อาการทางคลินิกอย่างเดียวเพียงร้อยละ 51 และการตรวจพบว่ามี *wheezing* เป็นเพียงปัจจัยเดียวที่จะสามารถ ทำนายได้ว่ามีโอกาสตรวจพบทางเดินหายใจผิดปกติอย่างอื่นร่วมด้วย ดังนั้นเด็กที่มีอาการหายใจมีเสียงผิดปกติตั้งแต่เกิด ควรได้รับการตรวจ ประเมินโดยการส่องกล้องตรวจในทางเดินหายใจ ถึงแม้ว่าจะมีอาการ และอาการแสดงที่เข้าได้กับ *laryngomalacia* อย่างชัดเจน และไม่พบ อาการทางคลินิกอื่น ๆ ร่วมด้วย

คำสำคัญ

:

การส่องกล้องตรวจทางเดินหายใจ, ภาวะอ่อนตัวของกล่องเสียง, การหายใจเสียงดังผิดปกติ, *wheezing*.

Laryngomalacia is the most common cause of congenital stridor in pediatric patients.<sup>(1-5)</sup> The diagnosis of this condition in most patients is based on typical clinical symptoms and signs which consist of noisy breathing with inspiratory stridor on physical examination. Inspiratory stridor is precipitated by crying, sucking or being placed in supine position and improves when they are changed to prone position. Laryngomalacia may occur as an isolated lesion or associated with other anomalies of the airway or other organ systems. Studies in the past<sup>(4,6)</sup> found that infants with stridor had higher portion of congenital airway anomalies than normal infants. In addition, Friedman EM. *et al*<sup>(7)</sup> found that 18.8 % of infants with stridor had multiple airway anomalies. Some studies found that laryngomalacia was associated with 19-24 % of tracheobronchial anomalies.<sup>(8-11)</sup> Laryngobronchoscope was used to diagnose laryngomalacia and ruled out associated and other airway anomalies.<sup>(12)</sup> We often found other airway anomalies with laryngomalacia in patients presenting with stridor. Furthermore, in some patients, the initial diagnosis was actually misleading and resulted in delay diagnosis. However, in general pediatric practices, pediatric laryngobronchoscope is not always available in most community hospitals.

Thus, this study is designed to determine the accuracy of clinical diagnosis of isolated laryngomalacia in infants with congenital stridor and to further identify clinical predictors of associated airway anomalies in infants with laryngomalacia.

## Methods

We retrospectively reviewed medical records of patients aged under 15 years old who underwent flexible fiberoptic bronchoscopy (FFB) under various

indications at King Chulalongkorn Memorial Hospital, during January 2000 - December 2004 (5 years) following all of the inclusion criteria : 1) Congenital stridor; 2) Suspected to have laryngomalacia ; and 3) Need for completely examined of both the upper and lower airways by flexible fiberoptic bronchoscope (FFB). Missing medical records or incomplete data were excluded.

The recruited patients were later classified into 3 groups according to the findings of flexible fiberoptic bronchoscopy as follows: Group I, isolated laryngomalacia because laryngomalacia was the only bronchoscopic finding; Group II, airway anomalies associated with laryngomalacia because to laryngomalacia was found associated with at least 1 airway anomaly; and Group III, No laryngomalacia was found but bronchoscopy detected other airway anomalies. The patients in group I and II were compared to identify the accuracy of clinical diagnosis of isolated laryngomalacia with typical presentations which consists of: 1) stridor related body position or activity; 2) No feeding problem; 3) No failure to thrive; and, 4) No hoarseness of voice. Also, we tried to identify clinical factors that helped us predict associated airway anomalies in infants with laryngomalacia.

**Data collection:** The collected data were consisted of demographic information such as age, sex, past medical history and treatment, as well as their current illness such as onset and duration of stridor, characteristics of the stridor, precipitating factors, associated symptoms, physical examination, radiologic findings, and the details of bronchoscopic procedure including complications and further investigations when more information were needed to reach the final diagnosis.

**Statistical analysis:** All data were recorded by using Microsoft Access software (version 2003). It was shown as median (age, onset and duration of stridor), percentage (gender, history of stridor, current illness and physical examination). All statistical analyses were performed using SPSS software (version 11.5). We analyzed categorical variables by Chi-square test and continuous variables by Mann-Whitney U Test. A  $p$  value of  $<.05$  was considered significant.

## Results

There were 126 infants presented with congenital stridor. According to the inclusion criteria, 38 infants (30.1 %) with clinical diagnosis of laryngomalacia were recruited (Fig. 1). There were 23 boys and 15 girls. The median age at diagnosis was 4 months (9 days – 35 months); the median age at onset of stridor was 0.5 month (birth – 12 months) and the median duration of stridor was 2.5 months (7 days – 30 months) (Table 1-3). Most all patients had no underlying diseases; the most common underlying diseases were congenital heart diseases and neurodevelopmental delayed. (Table 4). The patients were classified into 3 groups as followings: isolated laryngomalacia 18 cases (47.4 %); laryngomalacia with associated airway anomalies, 13 cases (34.2 %); and non laryngomalacia, 7 cases (18.4 %). Airway anomalies consisted of tracheomalacia 7 cases (53.8 %), tracheobronchomalacia 3 cases (23.1 %), subglottic stenosis 2 cases (15.4 %), vocal cord paralysis, laryngeal cyst

and tracheal bronchus 1 case (7.7 %) for each lesion. The diagnosis of the non-laryngomalacia group comprised of the following: normal study, 4 cases (57.1 %), 2 cases (28.6 %); for adenoid hypertrophy with collapsing upper airway, and mild tracheomalacia 1 case (14.3 %). (Table 5).

**Accuracy of clinical diagnosis of isolated laryngomalacia:** The typical clinical symptoms of isolated laryngomalacia including stridor related to body position or activity, absence of feeding problems, normal growth and absence of hoarseness gave 50.0 %, 53.8 % and 51.6 % of sensitivity, specificity and accuracy, respectively. Six patients with typical clinical features of isolated laryngomalacia had associated airway anomalies. These anomalies were, namely: tracheomalacia (4 cases), vocal cord paralysis (1 case) and subglottic stenosis (1 case). These findings confirm the necessity of performing flexible fiberoptic bronchoscopy in these young children. (Table 6).

**Clinical predictors of other airway anomalies in infants with laryngomalacia:** In addition, our study demonstrated that wheezing was the only single clinical sign that can predict the presence of associated airway anomalies in infants with laryngomalacia with 100 % specificity and 71 % accuracy. However, the patient's age at the time of diagnosis, onset and duration of stridor, stridor related to body position, stridor related to feeding, feeding problems and hoarseness were not the significant predictors (Table 7).

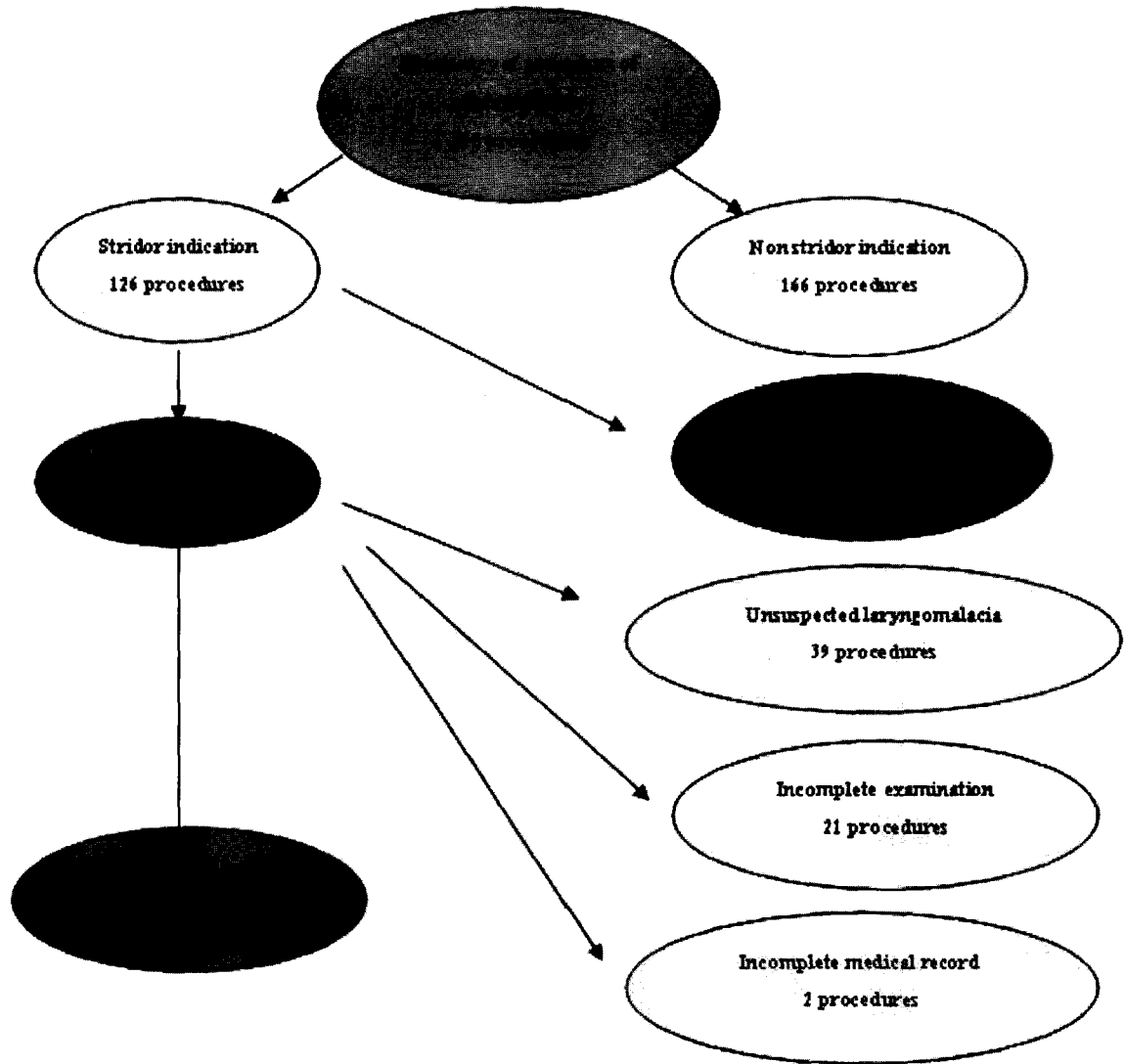

Figure 1. Diagram of patient selection.

Table 1. Age (months) distribution of enrolled patients.

Age (month)	Number (%)
0 - 3	14 (36.8)
4 - 6	9 (23.7)
7 - 9	2 (5.3)
10 - 12	3 (7.9)
13 - 15	5 (13.2)
16 - 18	1 (2.6)
19 - 21	1 (2.6)
22 - 24	1 (2.6)
> 24	2 (5.3)



**Table 2.** Onset (months) of stridor.

Onset of Stridor (Month)	Number (%)
0-1	19 (50.0)
1	4 (10.5)
2	5 (13.1)
3	2 (5.3)
4	2 (5.3)
5	3 (7.9)
9	2 (5.3)
12	1 (2.6)

**Table 3.** Duration (months) of stridor at the time of evaluation.

Duration of stridor (month)	Number (%)
1	13 (34.2)
2	6 (15.8)
3	5 (13.2)
4	3 (7.9)
7	2 (5.3)
8	1 (2.6)
12	3 (7.9)
18	2 (5.3)
19	1 (2.6)
24	1 (2.6)
30	1 (2.6)

**Table 4.** Underlying diseases of the infants with congenital stridor.

Underlying diseases	Number of patients (%)
	(N=38)*
No underlying disease	23 (60.5)
Congenital heart disease	6 (15.8)
Craniofacial anomalies	4 (10.5)
Epilepsy	3 (7.9)
Down syndrome	3 (7.9)
Neurodevelopmental delay	2 (5.3)
GERD / swallowing dysfunction	2 (5.3)
CCAM**	1 (2.6)
ALL s/p BMT**	1 (2.6)

\* Some patients had more than 1 underlying disease.

\*\* GERD : Gastroesophageal reflux disease

CCAM : Congenital cystic adenomatoid malformation

ALL : Acute lymphocytic leukemia

s/p : status post

BMT : Bone marrow transplantation

**Table 5.** Group classification of FFB findings.

Group	Findings
Group 1	Isolated laryngomalacia
Group 2	Airway anomalies associated laryngomalacia
Group 3	No laryngomalacia

**Table 6.** Accuracy of clinical diagnosis of isolated laryngomalacia.

Clinical symptoms	Laryngomalacia		Total
	Isolated	Airway anomalies	
Typical	9	6	15
Atypical	9	7	16
Total	18	13	31

**Table 7.** Clinical predictors of other airway anomalies in infants with laryngomalacia.

Clinical Characteristics	Laryngomalacia		P Value
	Isolated (N=18)	Airway anomalies (N=13)	
Age (months)	5	6	ns
Onset (month)	0.5	1	ns
Duration (months)	3	3	ns
<b>Gender</b>			
Boy : Girl	12:6	8:5	
<b>History</b>			
Stridor related to activity/body position	14	15	ns
Stridor related to feeding (sucking)	3	9	ns
Feeding problems	4	5	ns
Hoarseness	0	3	ns
<b>Physical examinations</b>			
Failure to thrive	7	3	ns
Pectus excavatum	1	4	ns
Chest retraction	7	8	ns
Biphasic stridor	2	1	ns
Wheezing	0	4	0.023**

**Table 8.** Validity of clinical predictors of airway anomalies associated laryngomalacia.

Clinical factors	Sensitivity	Specificity	PPV	NPV	Accuracy
Feeding problems	39	78	56	64	61
Hoarseness	23	100	100	64	68
Failure to thrive	23	61	30	52	45
Pectus excavatum	31	94	90	65	68
Chest retraction	62	61	53	69	61
Biphasic stridor	8	89	33	57	55
Wheezing	31	100	100	67	71

## Discussion

We retrospectively reviewed our findings of fiberoptic bronchoscope at King Chulalongkorn Memorial Hospital during the past 5 years. Compared to the study of Deerojanawong *et al.*<sup>(13)</sup>, this study focuses on the patients who presented with congenital stridor. We have found the number of our patients were twice of Deerojanawong's. The increased number of patients may be due to our higher convenience and safety to perform FFB as well as more number of the staff, better equipment and monitoring procedures. In addition, we also had more patients, especially the immunocompromised ones, e.g., hematologic malignancy or primary immunocompromised hosts such as HIV infection.

Most patients who experienced multiple FFB had lower airway anomalies such as tracheal stenosis. Multiple corrections and post-operative re-evaluation with FFB were needed. The present study showed that laryngomalacia was the most common findings in infants presenting with stridor similar to previous study.<sup>(9, 14)</sup> The total number of patients diagnosed with laryngomalacia were 67 (53.2 %) cases (36 were excluded). There were 38 patients enrolled in our study (30.2 % of stridor patients), 31 patients had laryngomalacia (24.6 %). Compared to previous studies, that found ranged between 36-65 % depended on the study and inclusion criteria.<sup>(4, 13, 15-16)</sup> However, the number of our patients that we proved to have laryngomalacia was higher when compared to that of Ungkanont K. *et al.*<sup>(6)</sup> (19.3 %) in which all their patients were infants less than 1 month old while whereas the patients in this study were more older. We found isolated laryngomalacia in 47 % and 34.2 % of laryngomalacia which were associated with

airway anomalies similar to previous reports.<sup>(8, 15-16)</sup>

Their age of patients with isolated laryngomalacia was ranged between 9 days – 35 months, onset of stridor was found since birth – 12 months and the duration of stridor before diagnosis was made were 7 days – 30 months that were also consistent with that of Daniel RO. *et al.*<sup>(8)</sup>

Generally, FFB is a very safe procedure and may have a few complications with non serious events such as transient desaturation, brief apnea, minor tissue trauma which rapidly resolved within a short period after removal of FFB together with oxygen supplement. In our study, a few complications occurred including transient desaturation (6), airway edema (3). However, there was no serious adverse detected. This therefore revealed a high index of safety of the procedure.<sup>(7, 14, 17-20)</sup>

Ours study demonstrated 50.0 % sensitivity, 53.8 % specificity and 51.6 % accuracy in the use of clinical symptoms alone to diagnose isolated laryngomalacia. (Table 8). This is not surprising. The low validity may be resulted from inaccuracy of history taking and physical examination by a number of general physicians. Important factors that might cause low accuracy by using clinical diagnosis alone were the variation and severity of associated airway anomalies. Its symptoms could vary from asymptomatic to mark respiratory distress especially when having respiratory tract infections. In addition, associated airway anomalies in some could present with clinical symptoms and signs like laryngomalacia. Thus, these could make accurate diagnosis even more difficult. The present study found six patients with associated airway anomalies which were misdiagnosed as having isolated laryngomalacia.

Associated airway anomalies were found in 34.2 % of the patients with laryngomalacia which was consistent with previously reports.(19-35 %).<sup>(8, 15-16)</sup> Major pathologies of these patients were located in large airways such as tracheomalacia and tracheobronchomalacia. The less common one was located in the upper respiratory tract. We found only one patient with vocal cord lesion which is considered the second most common cause of stridor in children.<sup>(1, 21-22)</sup> Apart from patients with vocal cord lesions concomitant with hoarseness of voice which were excluded from this study. Our patients found with only vocal cord lesions seemed to be less than other studies.

Another purpose of this study is to further identify clinical predictors of other associated airway anomalies in infants with laryngomalacia to prevent future complications from undiagnosed airway anomalies. So far, we found only wheezing the significant clinical predictor that could help in diagnosis of associated airway anomalies. From our study, there were four infants detected with wheezing, i.e., tracheomalacia (2) and tracheobronchomalacia (2). As we known from the physiology, wheezing is a sign of lower airway obstruction. Therefore, infants with laryngomalacia together with wheezing should be regarded as having higher hidden risk of associated lower airway anomalies. They should be promptly referred to pediatric pulmonologists for further evaluation.

Hoarseness of voice is another clinical factor that had high specificity (100 %) of associated airway anomalies, but it did not reach the level of statistically significance (Table 4) due to too the small number of studied patients (n=3). However, in general, a

number of healthy infants who have upper respiratory tract infections may also experience a period of hoarseness. Thus, we could not make any conclusion that associated hoarseness is the clinical predictor of associated airway anomalies in infants with laryngomalacia. Future large prospective clinical trial may be required to further identify the association between clinical indicators and associated airway anomalies of infants with laryngomalacia.

### Acknowledgements

We thank all the attendants and fellows of the Pediatric Pulmonary and Critical Care Divisions, King Chulalongkorn Memorial Hospital, Bangkok, Thailand. for assisting us in performing flexible fiberoptic laryngobronchoscopy.

### References

1. Mancuso RF. Stridor in neonates. *Pediatr Clin North Am* 1996 Dec; 43(6):1339 - 56
2. Brodsky L. Congenital stridor. *Pediatr Rev* 1996 Nov; 17(11): 408 -11
3. Leung AK, Cho H. Diagnostic of stridor in children. *Am Fam Physician* 1999 Nov;60(8): 2289 - 96
4. Holinger LD. Etiology of stridor in the neonate, infant and child. *Ann Otol Rhinol Laryngol* 1980 Sep; 89(5 Pt 1): 397-400
5. Cotton RT, Reilly JS. Congenital malformations of the larynx. In: Bluestone CD, Stool SE, eds. *Pediatric Otolaryngology*. Philadelphia: WB Saunders, 1983:1300 -1
6. Ungkanont K, Friedman EM, Sulek M. A retrospective analysis of airway endoscopy in patients less than 1 month old. *Laryngoscope* 1998 Nov;108(11): 1724-8

7. Friedman EM, Williams M, Healy GB, McGill TG. Pediatric endoscopy: a review of 616 cases. *Ann Otol Rhinol Laryngol* 1984 Sep;93 (5 Pt 1): 517-9
8. Olney DR, Greinwald JH, Jr., Smith RJ, Bauman NM. Laryngomalacia and its treatment. *Laryngoscope* 1999 Nov;109(11):1770-5
9. Wood RE. The diagnostic effectiveness of the flexible bronchoscope in children. *Pediatr Pulmonol* 1985 Jul; 1(4): 188-92
10. Sanchez I, Navarro H, Mendez M, Holmgren N, Caussade S. Clinical characteristics of children with tracheobronchial anomalies. *Pediatr Pulmonol* 2003 Apr; 35(4): 288-91
11. Masters IB, Chang AB, Patterson L, Wainwright C, Buntain H, Dean BW, Francis PW. Series of laryngomalacia, tracheomalacia and bronchomalacia disorder and their associations with other conditions in children. *Pediatr pulmonol* 2002 Sep;34(3):189-95
12. Bluestone CD, Healy GB, Cotton RT. Diagnosis of laryngomalacia is not enough !. *Arch Otolaryngol Head Neck Surg* 1996 Dec; 122(12):1417-8
13. Deerojanawong J, Prappal N, Sritippayawan S. A 10 year review of pediatric laryngoscopy and bronchoscopy at King Chulalongkorn Memorial Hospital. *Chula Med J* 1999 Jun; 43(6): 361-71
14. Hoeve LJ, Rombout J. Pediatric laryngobronchoscopy. 1332 procedures stored in a data base. *Int J Pediatr Otorhinolaryngol* 1992 Jul; 24(1): 73-82
15. Nussbaum E, Maggi JC. Laryngomalacia in children. *Chest* 1990 Oct; 98(4): 942-4
16. Lis G, Szczerbinski T, Cichocka-Jarosz E. Congenital stridor. *Pediatr pulmonol* 1995 Oct; 20(4): 220-4
17. Cohn RC, Kerscmar C, Dearborn D. Safety and efficacy of flexible endoscopy in children with bronchopulmonary dysplasia. *Am J Dis Child* 1988 Nov;142(11): 1225-8
18. Liebler JM, Markin CJ. Fiberoptic bronchoscopy for diagnostic and treatment. *Crit Care Clin* 2000 Jan; 16(1): 83-100
19. Nussbaum E. Pediatric fiberoptic bronchoscopy: Clinical experiences with 2,836 bronchoscopies. *Pediatr Crit Care Med* 2002 Apr; 3(2):171-6
20. Bar-Zohar D, Sivan Y. The yield of flexible fiberoptic bronchoscopy in pediatric intensive care patients. *Chest* 2004 Oct;126(4):1353-9
21. Richardson MA, Cotton RT. Anatomic abnormalities of the pediatric airway. *Pediatr Clin North Am* 1984 Aug;31(4):821-34
22. Simon NP. Evaluation and management of stridor in the newborn. *Clin Pediatr (Phila)* 1991(Apr); 30(4): 211-6