

The Thai Journal of Veterinary Medicine

Volume 5
Issue 1 March 1975

Article 2

1-1-1975

What is Your Diagnosis?

Pranee Tuntivanich

Follow this and additional works at: <https://digital.car.chula.ac.th/tjvm>



Part of the [Veterinary Medicine Commons](#)

Recommended Citation

Tuntivanich, Pranee (1975) "What is Your Diagnosis?," *The Thai Journal of Veterinary Medicine*: Vol. 5: Iss. 1, Article 2.

DOI: <https://doi.org/10.56808/2985-1130.3366>

Available at: <https://digital.car.chula.ac.th/tjvm/vol5/iss1/2>

This Article is brought to you for free and open access by the Chulalongkorn Journal Online (CUJO) at Chula Digital Collections. It has been accepted for inclusion in The Thai Journal of Veterinary Medicine by an authorized editor of Chula Digital Collections. For more information, please contact ChulaDC@car.chula.ac.th.

What is Your Diagnosis?

*Pranee Tuntivanich D.V.M.,M.S. in Rad.



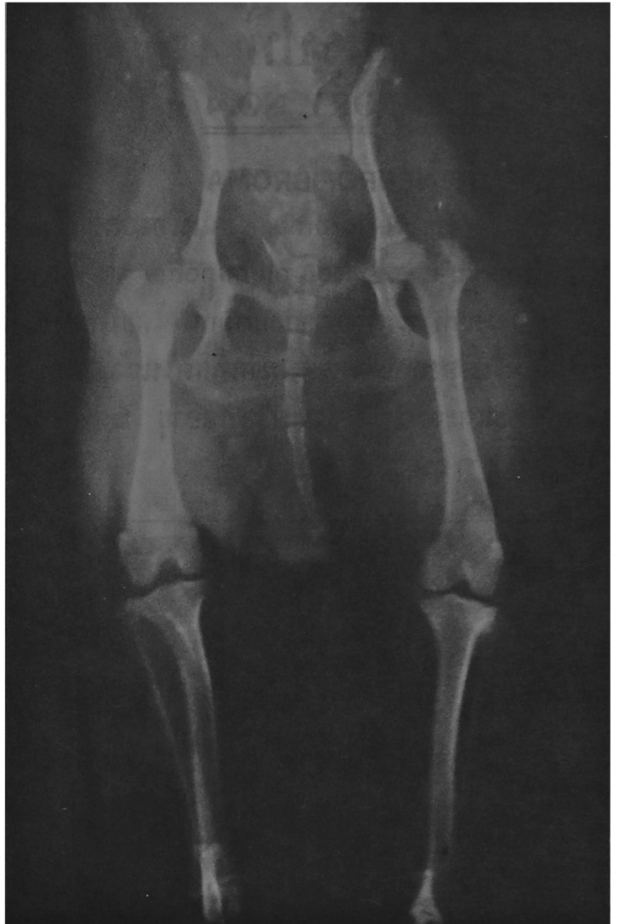

Ventro - dorsal position of the pelvis of a female Poodle

History

One and a half year old female Poodle with the history of walking with three legs. The animal cannot use the right hind limb and carry that leg at all time. The clinical sign seems to get worse with the duration of one month. No evidence of trauma is seen.

Give your diagnosis and turn to page . . . 671