

12-1-1989

Pulmonary nocardia caviae infection: a case report in neonate

Supatra Limudompom

Naunchan Prapphal

Ariya Chindampom

Pongsak Wannakrairot

Kawee Pupaibul

Follow this and additional works at: <https://digital.car.chula.ac.th/clmjjournal>



Part of the [Medicine and Health Sciences Commons](#)

Recommended Citation

Limudompom, Supatra; Prapphal, Naunchan; Chindampom, Ariya; Wannakrairot, Pongsak; and Pupaibul, Kawee (1989) "Pulmonary nocardia caviae infection: a case report in neonate," *Chulalongkorn Medical Journal*: Vol. 33: Iss. 12, Article 9.

Available at: <https://digital.car.chula.ac.th/clmjjournal/vol33/iss12/9>

This Case Report is brought to you for free and open access by the Chulalongkorn Journal Online (CUJO) at Chula Digital Collections. It has been accepted for inclusion in Chulalongkorn Medical Journal by an authorized editor of Chula Digital Collections. For more information, please contact ChulaDC@car.chula.ac.th.

Pulmonary nocardia caviae infection: a case report in neonate.

Supatra Limudomporn*

Naunchan Prapphal*

Ariya Chindamporn**

Pongsak Wannakrairot***

Kawee Pupaibul**

Limudomporn S, Prapphal N, Chindamporn A, Wannakrairot P, Pupaibul K. Pulmonary nocardia caviae infection: a case report in neonate. Chula Med J 1989 Dec; 33(21):949-953

Pulmonary infections caused by Nocardia caviae are very rare. Only few pediatric cases were reported in the world's literatures. We report a newborn patient presenting with a pulmonary infection resembling infected congenital lung cyst. The patient expired on the third day of admission. Identification of the organism by gram and acid fast stain and culture of the respiratory secretion is essential for diagnosis and proper management.

Reprint request: Limudomporn S, Department of Pediatrics, Faculty of Medicine, Chulalongkorn University, Bangkok 10330, Thailand.

Received for publication. May 8, 1989.

* Department of Pediatrics, Faculty of Medicine, Chulalongkorn University.

** Department of Microbiology, Faculty of Medicine, Chulalongkorn University.

*** Department of Pathology, Faculty of Medicine, Chulalongkorn University.

สุภัทรา ลิ่มอุดมพร, นวลจันทร์ ปราบพาล, อริยา จินตามพร, พงษ์ศักดิ์ วรรณไกรโรจน์. ปอดอักเสบจากโนคาร์เดีย คาเวีย: รายงานผู้ป่วยเด็กแรกเกิด 1 ราย. จุฬาลงกรณ์เวชสาร 2532 ธันวาคม; 33(12): 949-953

Nocardia caviae เป็นเชื้อแบคทีเรียที่ทำให้เกิดโรคในสัตว์เป็นส่วนใหญ่ รายงานผู้ป่วยเด็กที่เกิดอาการปอดอักเสบจากเชื้อดังกล่าว ในวารสารทางการแพทย์ทั้งในและต่างประเทศมีน้อยมาก บทความนี้เป็นรายงานผู้ป่วยเด็ก 1 ราย อายุ 29 วัน รับไว้โรงพยาบาลจุฬาลงกรณ์ด้วยอาการปอดอักเสบ ได้รับการวินิจฉัยแรกรับเป็น *infected congenital lung cyst* ผู้ป่วยมีอาการหายใจวาย และเสียชีวิตหลังรับไว้ในโรงพยาบาล 3 วัน การเพาะเชื้อจากสิ่งตรวจในท่อช่วยหายใจ พบ *Nocardia caviae* การย้อมเสมหะหรือสิ่งตรวจจากคอ โดยวิธี gram และ acid fast ยังคงมีบทบาทสำคัญในการวินิจฉัยขั้นต้นอันจะเป็นประโยชน์ในการรักษาต่อไป

Nocardia caviae, a soil saprophyte, was first isolated in 1924 from an infected ear of a Sumatran pig by Snijders⁽¹⁾. Although it causes fatal infections in animals, infections in humans are rarely reported. Causey⁽²⁾ reported thirteen isolations of *N.caviae* in 1974. Two pediatric patients were included in his report. The first one was a 9-year-old girl with osteomyelitis of the tibia and *N.caviae* was recovered from the sequestrum. Her underlying disease was chronic granulomatous disease. The other one was a 3-month-old infant with high fever and diarrhea. Her blood culture grew *N.caviae*. Three cases of disseminated *N.caviae* in adults were reported by Causey⁽¹⁾ and Arroyo⁽³⁾, two of these were immunocompromised.

In this report, we described a 29 day old neonate with fatal pulmonary infection caused by *N.caviae*.

Case report

A 29-day-old Thai male infant was admitted to Chulalongkorn hospital, Bangkok, in September 1986 with fever, cough and dyspnea for 3 days. He was delivered by cesarean section because of breech presentation with birth weight of 3,000 grams. The child's health had been normal except for mild neonatal jaundice. He was breast-fed. On admission, physical examination

demonstrated a drowsy neonate weighing 2,800 grams with rectal temperature of 37.5 C and respiratory rate of 60/min. Oral thrush, inspiratory stridor with suprasternal and subcostal retraction and decreased breath sound over the right upper lung field with occasional rhonchi were detected.

Laboratory data revealed hematocrit level of 45% and total white blood cell count of 37,600 cells/cu.mm. with 76% neutrophils, 23% lymphocytes, 1% eosinophils and normal platelet counts. The urinalysis was unremarkable and the erythrocyte sedimentation rate was 19 mm./hour. The total serum protein was 5.35 gm/100 ml. with an albumin of 2.6 gm/100 ml and a globulin of 2.75 gm/100 ml. The patient's capillary blood gas while he was in oxygen hood, showed pH 7.28, PaO₂ 162.6 mm.Hg, PaCO₂ 74.4 mm.Hg and bicarbonate 34.0 mmol/L. His blood electrolytes, liver enzymes and cerebrospinal fluid findings were normal. Chest x-ray showed a large non-calcified right anterior mediastinal mass with mediastinal shift to the left (Fig). The ultrasonogram showed a 4 × 4.5 × 6 cm. solid mass occupying superior, anterior and posterior mediastinum with multiple small ill defined low echoic areas.

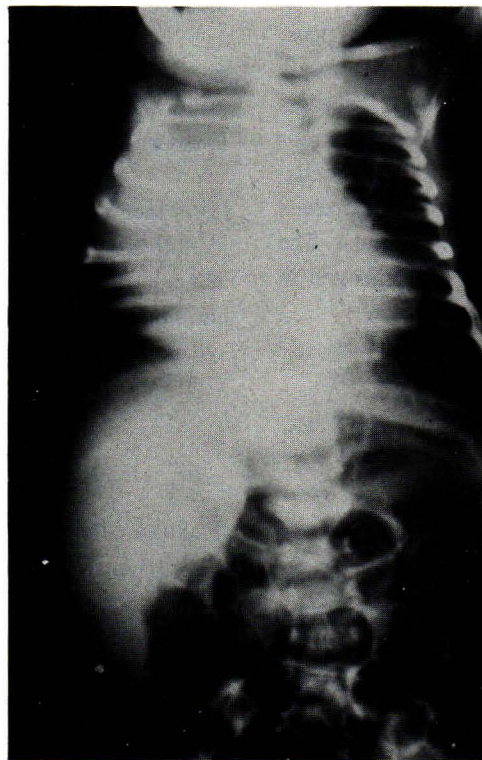

Figure Chest X-ray showed a large non-calcified right anterior mediastinal mass.

Endotracheal intubation was performed on the first day of admission because of respiratory failure secondary to upper airway obstruction. Massive greenish yellow thick mucous secretion was obtained and its gram stain showed numerous polymorphonuclear leukocytes without definite organisms. Cloxacillin and gentamicin had been given because of the suspicion of infected congenital lung cyst. In spite of ventilatory support and postural drainage, the patient developed intermittent cyanosis due to endotracheal tube obstruction from copious secretion. The patient remained afebrile on the second day of admission and his total white blood cell count showed marked leukocytosis of 67,400 cells/cu.mm with 64% neutrophils. Exploratory laparotomy and removal of the mass had been planned, but needle aspiration and decompression of the suspected infected cyst had to be done preoperatively because of his rapid deteriorating condition. The patient died on the third day of admission before being operated. The hemoculture gave a negative result and *N.caviae* was recovered from his tracheobronchial secretion.

Postmortem examination disclosed shift of the mediastinum and trachea to the left due to enlarged greenish white consolidated upper lobe of the right lung. Upon sectioning of the lungs, a wide area of liquefaction necrosis was found in the right upper lobe and the other lobes were focally congested and hemorrhagic. The trachea and bronchi were filled with thick greenish mucus.

Histologically, the right upper lobe was diffusely infiltrated with neutrophils and multiple small abscesses were formed. There were caseating like necrotic areas surrounded by chronic and acute inflammatory cells. Gram's and Gomori's stain of the pathologic lung revealed gram positive branching and slender filaments. The organism was indentified to be *N.caviae* by growth in lysozyme and decomposition of xanthine.

Discussion

Pulmonary nocardiosis may be presented as a solitary lung abscess, and acute necrotizing pneumonia, scattered infiltrates resembling miliary tuberculosis, a pulmonary mycetoma or a progressive fibrosis and extension to the pleura and chest wall.⁽⁴⁻⁷⁾ Usually, they were caused by *N.asteroides* whereas *N.caviae* has commonly been implicated as etiologic agents of mycetoma⁽⁸⁾. The previously reported cases of *N.caviae* infections were associated with mycetoma, skin abscess, osteomyelitis, primary pulmonary infiltrates and fatal disseminated diseases^(2,9).

To date, the youngest patient whose *N.caviae* had been isolated from the bemoculture was a 3-month-old female infant with fever and bloody diarrhea⁽²⁾. It remained doubtful whether of not it was the significant causative agent because she recovered with only supportive treatment.

Our case which was assumed to be immunocompromised by age had primary pulmonary infection without systemic dissemination. The patient most likely acquired his infection by inhalation. Clinical and radiologic diagnosis was first misinterpreted as infected congenital lung cyst. Unfortunately, the patient rapidly deteriorated and needle aspiration had to be done. The organism was later indentified as *N.caviae* so that the sensitive antibiotic had not been given before he died.

This report shows that *N.caviae*, like the more common members of the genus, *N.asteroides* and *N.brasiliensis*, can cause fatal pulmonary infection in the newborn period.

The mortality rate among immunocompromised hosts including our patient is high. Nevertheless, early identification of the organism by gram stain, acid fast stain and culture results leading to administration of appropriate antibiotics can improve their survival rate.

References

1. Causey WA, Arnell A, Brinkèr J. Systemic nocardia *caviae* infection. Chest 1978 Mar;65(3) : 360-2
2. Causey WA. Nocardia *caviae* : a report of 13 isolations with clinical correlation. Appl Microbiol 1974 Aug;28(2) :193-8
3. Arroyo JS, Nichols S, Carroll GF. Disseminated nocardia *caviae* infection. Am J Med 1977 Mar;62(3) :409-12
4. Slack JM. Nocardia, nocardiosis and nocardio-mycosis. In: Actinomyces, Filamentous Bacteria Biology and Pathogenicity. minnesota: Burgess Publishing, 1975.111-18
5. Grossman CB, Bragg DG, Armstrong D. Roentgen manifestations of pulmonary nocardiosis. Radiology 1970 Aug;96(2) :325-330
6. Williams WH, Yergin BM, Olsen GN. Pulmonary nocardiosis, South Med J 1981 Aug; 74(8) :1007-10

7. Neu HC, Silva M, Haxzen E, Rosenheim SH. Necrotizing nocardial pneumonitis. *Ann Intern Med* 1967 Feb; 66(2) :274-84
8. Rippon JW. The pathogenic fungi and the pathogenic actinomycetes. In: *Medical Mycology*. 2 nd ed. Philadelphia : WB. Saunders, 1982.51-67
9. Peterson DL, Hudson LD, Sullivan K. Disseminated *Nocardia Caviae* with positive blood culture. *Arch Intern Med* 1978 Jul; 138 (7) : 1164-5