

6-1-2014

## Phenotypic Characterizations and Genetic Study of Progressive Rod-Cone Degeneration in Poodles in Thailand

Metita Sussadee

Janjira Phavaphutanon

Chaiyan Kasorndorkbua

Areerat Kongcharoen

Preenun Jitasombuti

*See next page for additional authors*

Follow this and additional works at: <https://digital.car.chula.ac.th/tjvm>



Part of the [Veterinary Medicine Commons](#)

---

### Recommended Citation

Sussadee, Metita; Phavaphutanon, Janjira; Kasorndorkbua, Chaiyan; Kongcharoen, Areerat; Jitasombuti, Preenun; Laopiem, Sudtisa; and Thayananuphat, Aree (2014) "Phenotypic Characterizations and Genetic Study of Progressive Rod-Cone Degeneration in Poodles in Thailand," *The Thai Journal of Veterinary Medicine*: Vol. 44: Iss. 2, Article 6.

DOI: <https://doi.org/10.56808/2985-1130.2562>

Available at: <https://digital.car.chula.ac.th/tjvm/vol44/iss2/6>

This Article is brought to you for free and open access by the Chulalongkorn Journal Online (CUJO) at Chula Digital Collections. It has been accepted for inclusion in The Thai Journal of Veterinary Medicine by an authorized editor of Chula Digital Collections. For more information, please contact [ChulaDC@car.chula.ac.th](mailto:ChulaDC@car.chula.ac.th).

---

# Phenotypic Characterizations and Genetic Study of Progressive Rod-Cone Degeneration in Poodles in Thailand

## Authors

Metita Sussadee, Janjira Phavaphutanon, Chaiyan Kasorndorkbua, Areerat Kongcharoen, Preenun Jitasombuti, Sudtisa Laopiem, and Aree Thayananuphat

# Phenotypic Characterizations and Genetic Study of Progressive Rod-Cone Degeneration in Poodles in Thailand

Metita Sussadee<sup>1,2</sup> Janjira Phavaphutanon<sup>3</sup> Chaiyan Kasorndorkbua<sup>4</sup> Areerat Kongcharoen<sup>5</sup>

Preenun Jitasombuti<sup>6</sup> Sudtisa Laopiem<sup>7</sup> Aree Thayananuphat<sup>3\*</sup>

## Abstract

Progressive rod-cone degeneration (PRCD) is one of several groups of inherited progressive retinal atrophy in dogs. This study aims to describe the characterization of phenotypic appearance and demonstrate the responsible gene mutation, including analysis of the allele frequency of *PRCD* in Poodle dogs in Thailand. All 10 Poodles with clinical signs of PRCD were identified by a history of progressive vision loss, an abnormal obstacle test, and fundic appearance. Genetic testing of *PRCD* gene mutation using the Polymerase Chain Reaction and Restriction Fragment Length Polymorphism technique was performed in all dogs. The result confirmed that all 10 dogs were affected. The affected Poodles had presented age at first examination at  $8.9 \pm 2.33$  years. Typical findings of retinal changes were bilateral retinal degeneration with tapetal hyperreflectivity, retinal vessel attenuation and optic disc atrophy. The electroretinogram from 7 affected dogs revealed non-detectable wave amplitude and implicit time in the session of rod responses in all dogs whereas small wave amplitude of cone response was recorded in 4 dogs. Histopathological examination of an affected eye revealed the collapse of the nuclear and photoreceptor layers. A prevalence of carriers in 50 Poodles was 12% while the allele frequency of mutant allele was 0.1. Genetic finding of *PRCD* in Poodles in Thailand corresponds to the previous report whereas the age onset of dogs presented from this disease and the age at complete blindness are much later than previously reported.

---

**Keywords:** electroretinography, gene mutation, Poodle, progressive rod-cone degeneration

---

<sup>1</sup>Center for Agricultural Biotechnology, Kasetsart University, Kamphaengsaen Campus, Nakhonpathom 73140, Thailand

<sup>2</sup>Center of Excellence on Agricultural Biotechnology: (AG-BIO/PERDO-CHE), Bangkok 10900, Thailand

<sup>3</sup>Department of Companion Animal Clinical Sciences, Faculty of Veterinary Medicine, Kasetsart University, Nakhonpathom 73140, Thailand

<sup>4</sup>Department of Pathology, Faculty of Veterinary Medicine, Kasetsart University, Bangkok 10900, Thailand

<sup>5</sup>Veterinary Teaching Hospital, Faculty of Veterinary Science, Mahidol University, Nakhonpathom 73170, Thailand

<sup>6</sup>Department of Surgery and Theriogenology, Faculty of Veterinary Medicine, Khon Kaen University, Khon Kaen 40002, Thailand

<sup>7</sup>Center of Veterinary Research and Service, Faculty of Veterinary Medicine, Kasetsart University, Kamphaengsaen Campus, Nakhonpathom 73140, Thailand

\*Correspondence: foetatn@ku.ac.th

## Introduction

Progressive rod-cone degeneration (PRCD) is the most common form of late onset progressive retinal atrophy (PRA) which has been described in more than 100 domestic dog breeds worldwide (Acland et al., 1998; Petersen-Jones, 2005; Andre et al., 2008). This autosomal recessive photoreceptor degeneration has revealed that the point mutation of guanine to adenine substitution in the second codon of the exon1 of *PRCD* gene of canine chromosome 9, a region orthologous to the telomeric end of human chromosome 17, was the cause of disease. The mutation resulted in amino acid change from cysteine to tyrosine (TGC→TAC) which was identified in humans with autosomal recessive retinitis pigmentosa (Zangerl et al., 2006). Expression studies of this gene indicated the mainly expression in the retina with equal expression in the retinal pigment epithelium, photoreceptor, and ganglion cell layers (Zangerl et al., 2006). Affected dogs and human patients showed similar clinical signs of night blindness and eventually followed by total blindness because the disease degeneration usually began as a rod abnormality before the cone. Diagnosis of PRCD is based on clinical signs, fundic examination, histopathology, electroretinography (ERG), and molecular genetic testing (Acland et al., 1998; Aguirre and Acland, 2006; Ofri, 2008).

There are many phenotypic variation of clinical diagnosis and there has never been an in depth study and survey on PRCD of dog breeds in Thailand. The allele frequency of *PRCD* gene in affected dog breeds has been published only in Czech Republic (Dostal et al., 2011). Moreover, the Poodle is among 18 dog breeds (Zangerl et al., 2006) that affected with PRCD resulting in blindness, and causing stress for their owners. This report describes Poodle dogs with clinical signs of PRCD speculated by a history of vision loss, scotopic and photopic obstacle tests, ocular reflex tests, and fundic examination. Electroretinography and molecular testing of responsible gene mutation was performed. In addition, survey of allele frequency of the disease in Poodles in Thailand from May 2012- Jan 2013 was processed. These databases of disease diagnosis and genetic frequency will be beneficial for

veterinarians and breeders for future diagnosis and proper awareness with this disease.

## Materials and Methods

**Animal selection:** Seventy Poodle dogs were recruited for the present study. Ten normal dogs and ten dogs previously diagnosed with PRA based on ophthalmic examination and a history of visual impairment in dim light were included for characterization of *PRCD* gene mutation. For analysis of allele frequency, 50 Poodles at the age between 6 months to 12 years were randomly selected from dogs presented at Kasetsart University Veterinary Teaching Hospital with an unknown history.

**Ophthalmic examination and vision test:** Vision of 10 normal and 10 PRCD-suspected dogs was examined by a photopic/scotopic obstacle test. Complete ophthalmic examination was performed including menace response, dazzle reflex and pupillary light reflex. The anterior segment was examined using a portable slit lamp biomicroscope (SL-15, Kowa Optimed, Japan). Intraocular pressure was measured using a tonometer (TonoVet, iCare, Finland). Fundus pictures were captured with a binocular indirect ophthalmoscope (Vantage, Keeler Ltd, UK) in a dark room after electroretinographic examination.

**Electroretinography:** The ERGs were recorded from ten normal and seven PRCD-suspected dogs based on the owner allowance. All dogs were fasted for at least 10 hours application of topical anesthetic eye drops (0.5% tetracaine hydrochloride ophthalmic solution, Alcon, Belgium) and the artificial tear solution (Methocel 2%, OmniVision, Germany) between the corneal surface and the contact lens. The needle electrodes were inserted subcutaneously at 3 cm caudal to the lateral canthi and over the external occipital protuberance, as reference and ground, respectively. The signals from all electrodes were amplified with a bandpass filter by a preamplifier of the Handheld Multi-species ElectroRetinoGraph (HMsERG, Xenotec, USA). Placing electrodes was performed

**Table1** Sex, age onset noticed by the owners, age at first presentation, age at study and results of obstacle test at the study of PRCD-suspected Poodles

Dog No.	Sex	Age onset (year)	Age at first presentation (years)	Age at the study (years)	Obstacle test at the study		Cataract stage at the study
					Scotopic	Photopic	
1	Male	7	8	8	Neg	Neg	-
2	Male	11	13	15	Neg	Poor	Incipient
3	Male	9	10	10	Poor	Pos	Incipient
4	Male	11	11	13	Poor	Pos	Immature
5	Male	6	6	7	Neg	Poor	Immature
6	Female	5	6	6	Neg	Poor	-
7	Female	6	8	8	Neg	Poor	Immature
8	Female	7	7	9	Neg	Poor	-
9	Female	10	11	13	Neg	Poor	Immature
10	Female	7	9	9	Poor	Pos	Immature
<b>Mean±SD</b>		7.9±2.18	8.9±2.33	9.8±2.94			

Neg means negative, Pos means positive, - means no cataract formation



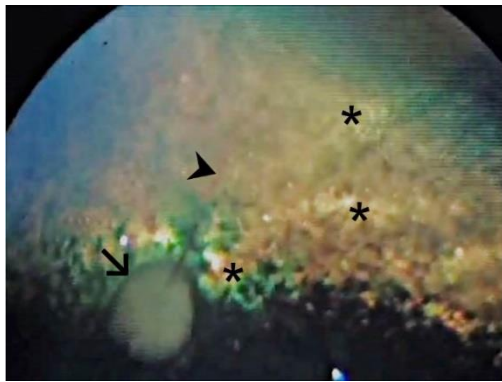

**Figure 1** A fundus picture from a nine-year-old Poodle affected with PRA (Dog 8) with retinal thinning causing mark tapetal hyperreflexion (\*) and retinal vessel attenuation (arrowhead). The optic disc was appearing pale (arrow) while the dog was still visual in bright light condition, but had no vision in dim light



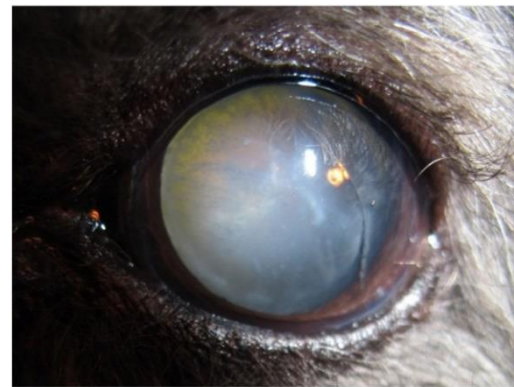

**Figure 2** An immature cataract in the right eye of a 7-year-old affected dog (Dog 5)

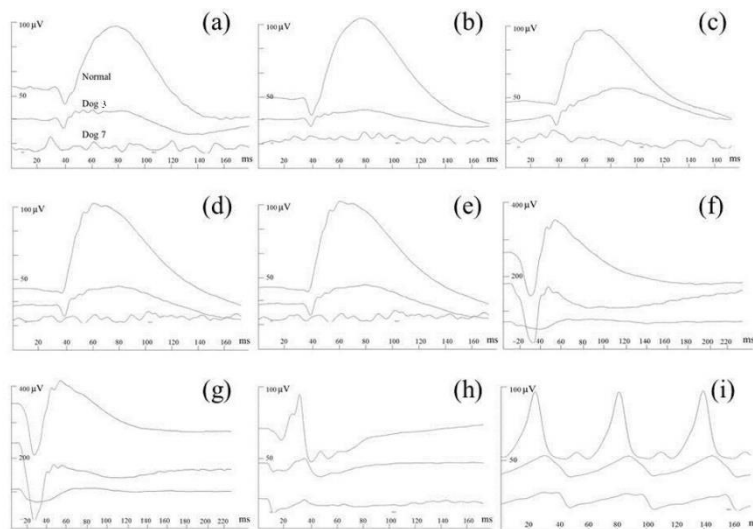

**Figure 3** ERG comparison graphs of normal and PRA-suspected dogs using the Dog Diagnostic protocol of HM sERG. The upper was 8-year-old normal Poodle, the middle and lower graphs were PRCD-suspected dogs, Dog 3 and 7 respectively. (a-e) rod response using 10 mcd.s/m<sup>2</sup> of light stimuli in dark condition, f: standard rod and cone response using 3 cd.s/m<sup>2</sup> of light stimuli, g: high-intensity rod and cone response using 10 cd.s/m<sup>2</sup> of light stimuli, h: Cone response using 3 cd.s/m<sup>2</sup> in the light after 10 minutes of light adaptation with 30 cd.s/m<sup>2</sup> of background light, i: cone flicker response to 30 Hz flickering light stimuli in the light adapted state. Note the affected dogs showed profoundly low a- and b- wave amplitudes

under light room condition. The recording room was quiet and free from electrical noise. The HM sERG flash stimulator was placed close to, but not touching, the dog's eye when making a test to minimize scatter rays. Impedance and baseline tests were performed before ERGs recording. These procedures would help for evaluation of noise levels in the environment. The ERGs were recorded automatically in dark condition using the standard protocol, Dog Diagnostic, recommended by the European College of Veterinary Ophthalmologists (Narfström et al., 2002).

**Histopathological examination:** Only the left eye of a PRCD-suspected dog (Dog 1) was enucleated with the owner permission. The eye was fixed in Bouin's solution overnight. The tissue was washed 6-8 hours in cold running tap water and dehydrated in 70% ethanol. The eye was subsequently embedded into paraffin blocks and sectioned into 4-µm thickness on a semi-automatic microtome at the level of the optic nerve and stained with hematoxylin and eosin (H&E) stain. The tissue sections were microscopically examined with bright-light microscopy.

**DNA testing:** Individual genomic DNA of 10 normal and 10 dogs with clinical signs of PRCD was extracted from 2 ml of peripheral blood in EDTA using the Phenol/Chloroform protocol DNA extraction. DNA quality and concentration were determined by a Spectrophotometer (NanoDrop 2000, Thermo Scientific, USA). The 346 bp DNA fragment of exon 1 of the PRCD locus was amplified using published primers sequence (Gentilini et al., 2009), forward (5'AGCCTCCTAATCCAGTGG3') and reverse (5'GTGCTCTGATGGGAAACC3'). Amplification conditions were 94 °C (2 min), followed by 45 cycles at 94 °C (15 sec), 55 °C (20 sec), 68 °C (20 sec), and final extension at 72 °C (10 min). Agarose gel (1.5%) electrophoresis and the gels screened under UV light were performed to confirm the PCR products. Then the PCR product was digested with restriction enzyme in specific DNA sequence (GT/AC) using *RsaI* endonuclease (FastDigest, Thermo Fisher Scientific, USA). 2% agarose gel electrophoresis of digested solution was performed to verify the disease status. To confirm the specific gene amplification, the amplified PCR products of 10 affected Poodle dogs and 10 normal



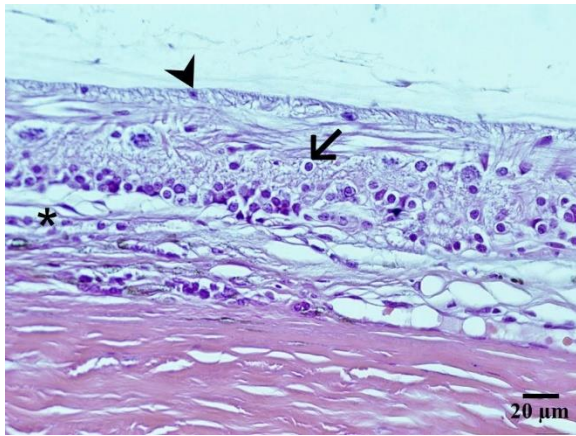

**Figure 4** The retina adjacent to the optic nerve of an 8-year-old poodle dog (Dog 1) showed retinal degeneration characterized by thinning of the retina, collapse of the nuclear and photoreceptor layers (\*), presence of gliosis (arrow), and few remaining ganglions (arrowhead). H & E, 40x



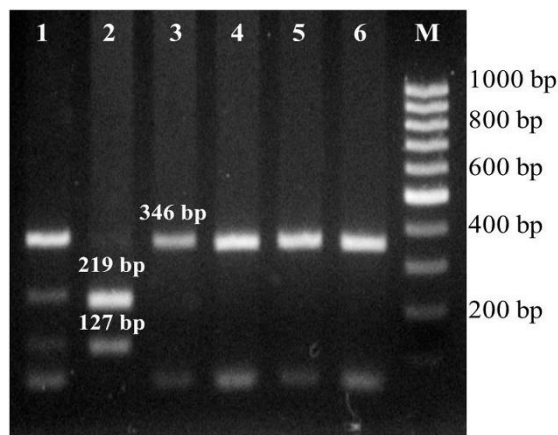

**Figure 5** The PCR products after digested with *RsaI* restriction enzyme that were separated in 2% agarose gel electrophoresis. The pattern of DNA fragments showed the PRCD-PRA status; lane 1 and 2 were carrier and affected dog (Dog 1) respectively, lane 3, 4, 5 and 6 were normal dogs

Poodle dogs were purified with PCR-clean up kit and directly sequenced using a standard protocol. All sequenced DNA fragments were analyzed with the published sequence of *PRCD* gene (EMBL Accession number: DQ390331.1)

Analysis of allele frequency in 50 Poodles was performed using the same technique of DNA extraction and PCR-RFLP. The allele frequency was determined from the genotype as homozygous normal, heterozygous and homozygous mutant.

## Results

**Clinical Characterization of PRCD-suspected Poodles:** All PRCD-suspected dogs were brought for ocular examination due to visual deficit. Both sexes were presented equally. Age onset of visual impairment noticing by the owners was  $7.9 \pm 2.18$  (5-11) years (Table 1). Only one dog had completely loss of vision at first visit (Dog 1). This dog had a history of progressive loss of vision starting at night time. The

other affected dogs remained partial vision, at least in the photopic condition. The mean age for all dogs at first examination was  $8.9 \pm 2.33$  (6-13) years. Seven suspected dogs (Dog 1, 2, 3, 6, 7, 9 and 10) had visual problems for greater than or equal to 1 year before being brought for diagnosis. Only 3 affected dogs (Dog 4, 5 and 8) were promptly brought for ocular examination after noticing their dogs' visual problem. Fundic appearance of all PRCD-suspected dogs included with tapetal hyperreflectivity, retinal vessel attenuation, and optic disc atrophy (Fig 1). Seven PRCD-suspected dogs had cataract at the incipient or immature stage at the study day. Five dogs (Dog 4, 5, 7, 9 and 10) had incipient cataract at the first presentation and showed immature stage at the study (Fig 2).

**Electroretinography:** ERG record consisted of 9 sessions of photoreceptor stimulation (Fig 3). ERGs of Dog 3 (10-year-old) and Dog 7 (8 year-old) showed a marked reduction of a- and b-wave amplitudes in all stimulation compared to ERG recordings in an 8-year-old normal Poodle. In the session of low light intensity stimulation (Fig 3 a-e), ERGs of Dog 3 showed extremely small in the amplitude and delay in the implicit time of b-wave while ERG waveform of Dog 7 was not recordable. Attenuated waveforms of both PRCD-suspected dogs were recorded when stimulated with high light intensity and flicker flash after 10 minutes of light adaptation. ERGs from Dog 5, 6, 9 were similar to Dog 7 while Dog 4 still had attenuated ERG waveform for rod response as Dog 3. Waveforms in Dog 1 revealed flat lines of all ERG recordings. (data not shown)

**Histopathological examination:** An enucleated eye from a PRCD-suspected dog (Dog 1) was microscopically examined under hematoxylin & eosin stain. The major lesions were confined to the retina. Thinning of the retina was profound, and characterized by collapse of the nuclear and photoreceptor layers, with loss of ganglion cell layer where few ganglion cells remained. The complete loss of the photoreceptor nuclei were noted (Fig 4).

**Genetic testing:** To identify the result, PCR product (346 bp) of wild type allele (TGC) was not digested by restriction endonuclease while mutant allele (TAC) was digested into two bands (219 bp and 127 bp) when separated in agarose gel electrophoresis. All patterns of allele (346 bp, 219 bp and 127 bp) were found in the carrier (Fig 5). The direct sequencing of PCR product of affected dogs exactly correlated with PCR-RFLP result (Fig 6). All PRCD-suspected dogs showed a fragment DNA sequences containing the *PRCD* gene. This gene had a homozygous mutation that caused amino acid change from cysteine to tyrosine (TGC → TAC) in the second codon of *PRCD* gene. Normal dogs showed wild type allele of TGC on the same locus. This result confirmed that all 10 PRCD-suspected dogs were affected.

**Allele frequency of PRCD gene mutation:** Prevalence of affected and carrier Poodle dogs were 4% (2/50) and



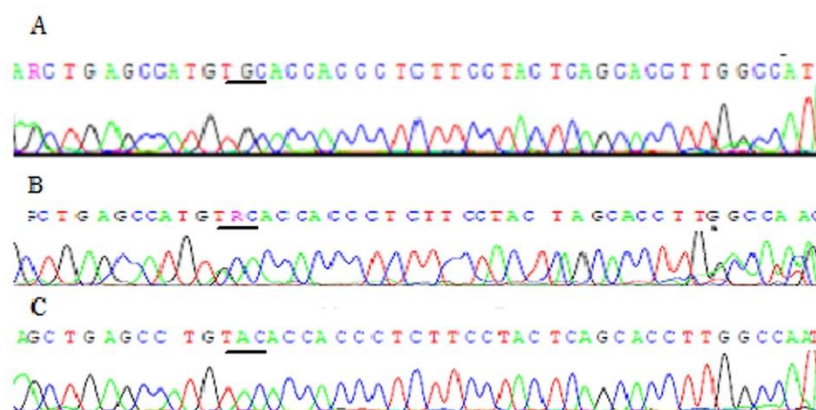

**Figure 6** Direct sequencing of PCR product spanning the site of exon 1 of the *PRCD* locus; A. Normal, B. Carrier and C. Affected (Dog 1). For the carrier, the DNA sequence of "R" is the coding of Guanine (G) and Adenine (A).

12% (6/50) respectively. The allele frequency of normal and mutant allele was 0.9 and 0.1 respectively.

### Discussion

The present study showed a variable onset (5-11 years) of PRCD in affected Poodles based on clinical observation. The range of the age onset was surprisingly much greater than previously reported, 3-5 years old (Petersen-Jones, 1998). Indeed, the entire age onset investigated in this study obtained from observation by the owners when their dogs had suffered from the progressing disease. Since the loss of vision only in dim light might be difficult to detect by the owners and the loss of vision in PRCD Poodles was slowly progressed, disease onset reported by the present study was possible much later than the actual onset. However visual impairment in dim light which was an early sign of the disease in Dog 3, 4, 10 was first recognized by the owners and confirmed by an experience veterinarian at the age of 9, 11, 7 years respectively. These results implied that much later age onset could be expected in clinical practice than the previous report.

Our observations revealed longer remained vision than the previous report which stated that complete blindness in Poodles usually occurred between 5-6 years (Acland et al., 1990). Only one dog (Dog 1) in the present study had completely loss of vision. Dog 3, 4 and 10 (10, 13 and 9 years of age respectively) remained normal vision in bright light and had visual impairment in dim light at study. The previous report was studied on dogs which most were maintained in the same laboratory animal facility. Variable of phenotypic severity between this study and the previous report might be determined by genetic and environmental modifiers (Aguirre and Acland, 2006). However, the rate of progression was believed to be faster in young affected dogs than in disease that developed later in life (Narfström and Petersen-Jones, 2007).

ERG could be used to determine the progression of the diseases. Our ERG results corresponded well to stages of the disease. ERG was widely used to detect PRA when cataract obscured fundus (Sandberg et al., 1986). However, for the electroretinographic diagnosis, normal parameters of ERG should be established. Because the results of

recording can vary by many factors such as types of recording equipment, anesthetic protocols, environmental factors, intrinsic factors of breed, and age ranges of animals (Ofri, 2002).

In PRA, the retinal tissue slowly died and released toxic by-products of cell death that were absorbed by the lens, causing lens damage and cataract development (Babizhayev and Deyev, 1989). Cataract formation in the present study was observed in quite a high number (7/10 dogs) when compared to a previous reported which revealed the concurrent cataract in 44% of dogs with PRA. However, that report mainly studied in Miniature Schnauzer which was accounted for 50% of all PRA cases (Park et al., 2009). A study in Republic of Korea surveyed the age at cataract formation revealed the mean age onset of cataract in the small dogs breed at  $8.3 \pm 3.9$  years. These included the common presumed etiologies of breed predisposition (53.9%), aging (23.2%) and PRA (7.6%), (Park et al., 2009). However, the age onset in affected Poodles in this study was quite late and Poodle is a breed predisposed to cataract formation. Therefore the cataract formation in these Poodles might result from aging, hereditary, disease condition, or a combination of any causes.

The mutation allele frequency of Poodle (0.1), a popular breeds in Thailand, corresponds to the mutation allele of Miniature Poodle (0.2) which was reported in Czech Republic gene mutation in 17 domestic dog breeds (Dostal et al., 2011).

This study revealed a correspondence of the phenotypic characterization observed from obstacle test, ophthalmoscopy, and electroretinography in retinal degeneration to genotypic characterization in Poodle dogs in Thailand. Clinical observation revealed that the age onset and remained vision was longer than expected. However, genetic defect of PRCD-PRA of Poodles in Thailand corresponded to the previous report (Zangerl et al., 2006). It is for the first time that the molecular testing has been applied to this disease in Thailand. Relatively high prevalence of the PRCD-carrier in Poodles (12%) indicated the beneficial of the genetic testing to identify PRCD-PRA status before breeding to avoid the transmission of affected allele to offspring.

### Acknowledgements

The authors would like to thank Center for Agricultural Biotechnology, Kasetsart University and Center for Agricultural Biotechnology: (AG-BIO/PERDO-CHE) for financially supporting part of this study.

### References

- Acland GM, Blanton SH, Boughman JA and Aguirre GD 1990. Segregation distortion in inheritance of progressive rod cone degeneration (prcd) in Miniature poodle dogs. *Am J Med Genet.* 35(3): 345-359.
- Acland GM, Ray K, Mellersh CS, Gu W, Langston AA, Rine J, Ostrander EA and Aguirre GD 1998. Linkage analysis and comparative mapping of canine progressive rod-cone degeneration (prcd) establish potential locus homology with retinitis pigmentosa (RP17) in humans. *Proc Natl Acad Sci.* 95(6): 3048-3053.
- Aguirre GD and Acland GM 2006. Models, mutants, and man: Searching for unique phenotypes and genes in the dog model of inherited retinal degeneration. In: *The dog and its genome.* EA Ostrander, U Giger and K Lindblad-Toh (ed). Cold Spring Harbor Laboratory Press. USA. 291-325.
- Andre C, Chaudieu G, Thomas A, Jongh O, Jegou JP, Chahory S, Clere B, Pilorge P and Brenac O 2008. Hereditary retinopathies in the dog: genetic fundamentals and genetic tests. *Prat Med Chir Anim Comp.* 43(2): 75-84.
- Babizhayev MA and Deyev AI 1989. Lens opacity induced by lipid peroxidation products as a model of cataract associated with retinal disease, *Biochim Biophys Acta.* 1004(1): 124-133.
- Dostal J, Hrdlicova A and Horak P 2011. Progressive rod-cone degeneration (PRCD) in selected dog breeds and variability in its phenotypic expression. *Vet Med (Praha).* 56(5): 243-247.
- Gentilini F, Rovesti GL and Turba ME 2009. Real-time detection of the mutation responsible for progressive rod-cone degeneration in Labrador Retriever dogs using locked nucleic acid TaqMan probes. *J Vet Diagn Invest.* 21(5): 689-692.
- Narfström K, Ekesten B, Rosolen SG, Spiess BM, Percicot CL, and Ofri R 2002. Guidelines for clinical electroretinography in the dog. *Doc Ophthalmol.* 105(2): 83-92.
- Narfström K. and Petersen-Jones SM 2007. Disease of the canine ocular fundus. In: *Veterinary ophthalmology.* 4<sup>th</sup> ed. K.N. Gelatt (ed.). Oxford: Blackwell Publishing, 944-1025.
- Ofri R 2002. Clinical electrophysiology in veterinary ophthalmology- the past, present and future. *Doc Ophthalmol.* 104(1): 5-16.
- Ofri R 2008. *Slatter's Fundamentals of Veterinary Ophthalmology.* 4<sup>th</sup> ed. Philadelphia: Saunders 478 pp.
- Park SA, Yi NY, Jeong MB, Kim WT, Kim SE, Chae JM and Seo KM 2009. Clinical manifestations of cataracts in small breed dogs. *Vet Ophthalmol.* 12(4): 205-210.
- Petersen-Jones SM 1998. A review of research to elucidate the causes of the generalized progressive retinal atrophies. *Vet J.* 155(1): 5-18.
- Petersen-Jones S 2005. Advance in the molecular understanding of canine retinal diseases. *J Small Anim Pract.* 46: 317-380.
- Sandberg MA, Pawlyk BS and Berson EL 1986. Full-field electroretinograms in miniature poodles with progressive rod-cone degeneration. *Invest Ophthalmol Vis Sci.* 27(7): 1179-1184.
- Zangerl B, Goldstein O, Philp AR, Lindauer SJP, Pearce-Kelling SE, Mullins RF, Graphodatsky AS, Ripoll D, Felix JS, Stone EM, Acland GM and Aguirre GD 2006. Identical mutation in a novel retinal gene causes progressive rod-cone degeneration in dogs and retinitis pigmentosa in humans. *Genomics.* 88: 551-563.



## บทคัดย่อ

### ลักษณะแสดงออกและการศึกษาทางพันธุกรรมของโรคจอประสาทตาเสื่อมในสุนัขพันธุ์พุดเดิล ในประเทศไทย

เมทิตา สัสดี<sup>1,2</sup> จันทรจิรา ภาวภูตานนท์<sup>3</sup> ไชยยันต์ เกษรดอกบัว<sup>4</sup> อาริรัตน์ คงเจริญ<sup>5</sup> ปริณัน จิตะสมบัติ<sup>6</sup>

สุดริษา เหล่าเปี่ยม<sup>7</sup> อารีย์ ทยานานุกัทร<sup>3\*</sup>

โรค progressive rod-cone degeneration (PRCD) เป็นรูปแบบหนึ่งของกลุ่มโรคจอประสาทตาเสื่อมทางพันธุกรรมในสุนัข การศึกษานี้มีวัตถุประสงค์เพื่อบรรยายลักษณะที่แสดงออกและระบุยีนที่เกี่ยวข้องกับการกลายพันธุ์รวมถึงวิเคราะห์ความถี่อัลลีลของยีน PRCD ในสุนัขพันธุ์พุดเดิลในประเทศไทย โดยทำการศึกษาในสุนัขพันธุ์พุดเดิลจำนวน 10 ตัวที่มีประวัติการสูญเสียการมองเห็นแบบค่อยเป็นค่อยไป มีความผิดปกติในการเดินผ่านสิ่งกีดขวางและมีความผิดปกติจากภาพจอประสาทตา ทำการระบุยีนกลายพันธุ์ด้วยเทคนิค PCR-RFLP ในสุนัขทุกตัว ผลการศึกษาทั้งหมดยืนยันการเป็นโรคของสุนัขทั้ง 10 ตัว สุนัขป่วยเริ่มเข้ารับการรักษาที่อายุเฉลี่ย  $8.9 \pm 2.33$  ปี ลักษณะความผิดปกติของภาพจอประสาทตาทั้งสองข้างที่พบได้แก่ ส่วน tapetum มีการสะท้อนแสงมากกว่าปกติ เส้นเลือดของจอประสาทตาบางลง และมีความเสื่อมของขั้วประสาทตา ผลการบันทึกคลื่นจอประสาทตาของสุนัขป่วย 7 ตัว พบว่าไม่สามารถบันทึกคลื่น amplitude และ implicit time ได้เมื่อกระตุ้นการทำงานของเซลล์รับแสงชนิด rod ในสุนัขป่วยทุกตัว ในขณะที่สามารถบันทึกคลื่น amplitude ได้เพียงเล็กน้อยเมื่อกระตุ้นการทำงานของเซลล์รับแสงชนิด cone ในสุนัขป่วย 4 ตัว ผลการตรวจทางจุลพยาธิวิทยาในสุนัขป่วย 1 ตัวพบความเสื่อมในชั้นเซลล์รับแสง การวิเคราะห์ทางพันธุกรรมในสุนัขพันธุ์พุดเดิลจำนวน 50 ตัว พบความชุกของยีนในสุนัขที่เป็นพาหะของโรค PRCD เท่ากับ 12% และมีความถี่ของอัลลีลกลายพันธุ์เท่ากับ 0.1 การศึกษานี้แสดงว่ายีนกลายพันธุ์ของโรค PRCD ในสุนัขพันธุ์พุดเดิลในประเทศไทยมีความสอดคล้องกับที่เคยมีรายงาน แต่อายุที่เจ้าของนำสุนัขเข้าตรวจเมื่อแสดงอาการและอายุที่สุนัขมีอาการตาบอดอย่างสมบูรณ์สูงกว่าที่เคยมีรายงาน

**คำสำคัญ:** การบันทึกคลื่นจอประสาทตา ยีนกลายพันธุ์ พุดเดิล โรคจอประสาทตาเสื่อมทางพันธุกรรม

<sup>1</sup>ศูนย์เทคโนโลยีชีวภาพเกษตร มหาวิทยาลัยเกษตรศาสตร์ วิทยาเขตกำแพงแสน จ. นครปฐม 73140

<sup>2</sup>ศูนย์ความเป็นเลิศด้านเทคโนโลยีชีวภาพเกษตร สำนักพัฒนาบัณฑิตศึกษาและวิจัยด้านวิทยาศาสตร์และเทคโนโลยี สำนักงานคณะกรรมการการอุดมศึกษา กรุงเทพฯ 10900

<sup>3</sup>ภาควิชาเวชศาสตร์คลินิกสัตว์เลี้ยง คณะสัตวแพทยศาสตร์ มหาวิทยาลัยเกษตรศาสตร์ วิทยาเขตกำแพงแสน จ. นครปฐม 73140

<sup>4</sup>ภาควิชาพยาธิวิทยา คณะสัตวแพทยศาสตร์ มหาวิทยาลัยเกษตรศาสตร์ บางเขน กรุงเทพฯ 10900

<sup>5</sup>โรงพยาบาลสัตว์ประจำทหาร คณะสัตวแพทยศาสตร์ มหาวิทยาลัยมหิดล จ. นครปฐม 73170

<sup>6</sup>ภาควิชาสัตวศาสตร์และวิทยาการสืบพันธุ์ คณะสัตวแพทยศาสตร์ มหาวิทยาลัยขอนแก่น จ.ขอนแก่น 40002

<sup>7</sup>หน่วยงานชั้นสูตโรคสัตว์ คณะสัตวแพทยศาสตร์ มหาวิทยาลัยเกษตรศาสตร์ วิทยาเขตกำแพงแสน จ. นครปฐม 73140

\*ผู้รับผิดชอบบทความ E mail: fvetatn@ku.ac.th