

9-1-2009

ECG Quiz

Chollada Buranakarl

Kris Angkanaporn

Winai Chansaisakorn

Follow this and additional works at: <https://digital.car.chula.ac.th/tjvm>



Part of the [Veterinary Medicine Commons](#)

Recommended Citation

Buranakarl, Chollada; Angkanaporn, Kris; and Chansaisakorn, Winai (2009) "ECG Quiz," *The Thai Journal of Veterinary Medicine*: Vol. 39: Iss. 3, Article 12.

DOI: <https://doi.org/10.56808/2985-1130.2185>

Available at: <https://digital.car.chula.ac.th/tjvm/vol39/iss3/12>

This Other is brought to you for free and open access by the Chulalongkorn Journal Online (CUJO) at Chula Digital Collections. It has been accepted for inclusion in The Thai Journal of Veterinary Medicine by an authorized editor of Chula Digital Collections. For more information, please contact ChulaDC@car.chula.ac.th.

ECG Quiz

Chollada Buranakarl^{1*} Kris Angkanaporn¹

Winai Chansaisakorn²



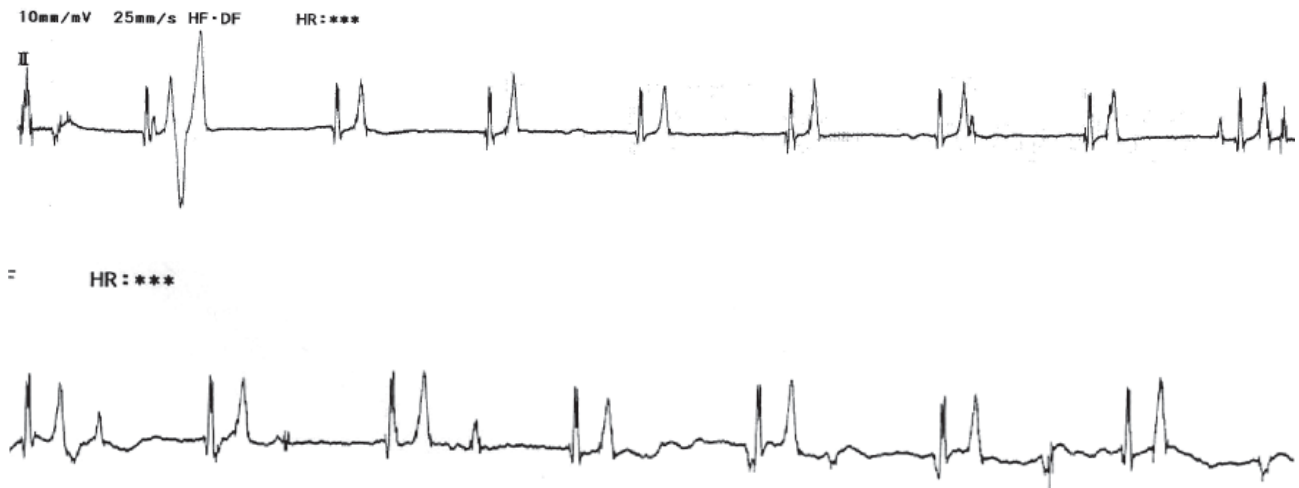

These lead II ECG strips were recorded from a 14 years old, castrated male, mixed breed dog, weighing 13.6 kg. The dog had non-productive cough, pale pink mucous membrane and normal appetite. Thoracic

radiograph revealed whole heart enlargement especially left atrium, elevated trachea and main stem bronchi with normal lung field.

Please answer before turning to the next page.

¹Department of Physiology, ²Small Animal Teaching Hospital, Faculty of Veterinary Science, Chulalongkorn University, Bangkok 10330, Thailand

*Corresponding author: bchollad@chula.ac.th

Interpretation



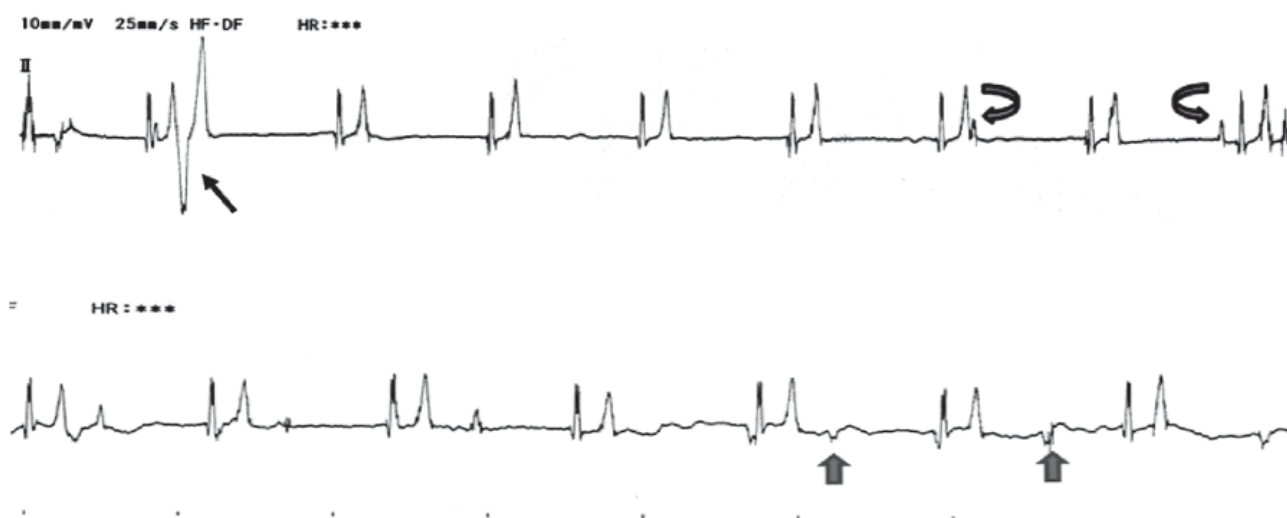

The atrioventricular dissociation with junctional escape rhythm

Heart rate is approximately 45 beats per minute. The QRS complexes were regular in rhythm with slow rate. Please notice that the QRS complexes occurred without preceded P wave suggested that the QRS complexes may be originated from the atrioventricular node (AV) node or tissues nearby. The escape rhythm represents a safety or rescuing mechanism that operates when normal pacemaker stops pacing. The negative P waves in junctional complexes may precede, be superimposed on or follow the QRS complex (arrows in 2nd strip). The rhythm of 45 beats per minute is corresponding to the pacemaker rhythm of AV node. On the first ECG strip, one premature ventricular complex was seen right after the regular junctional AV complex (straight arrow). The positive P waves can also be seen at the end of the strip (curve

arrow). These positive P waves may emerge periodically from sinoatrial node which cannot function properly while these impulses do not conduct through the AV node. The SA arrest with blocking normal AV transmission suggests the disease affected the normal natural pacemaker. The normal beats are overridden by ectopic rhythm which emerges near the AV node and possibly passing through normal Bundle of His. Therefore, the shape and duration of QRS are normal. The atropine challenge test is suggested in this case to demonstrate the rate and AV transmission of the impulses originated from SA node. The cardiac output in this dog may be adequate but frequent monitoring is important. If the disease is more advanced, an insufficient flow may occur and the animal may need an advanced treatment such as artificial pacemaker.